# Mucocele

# Pearls



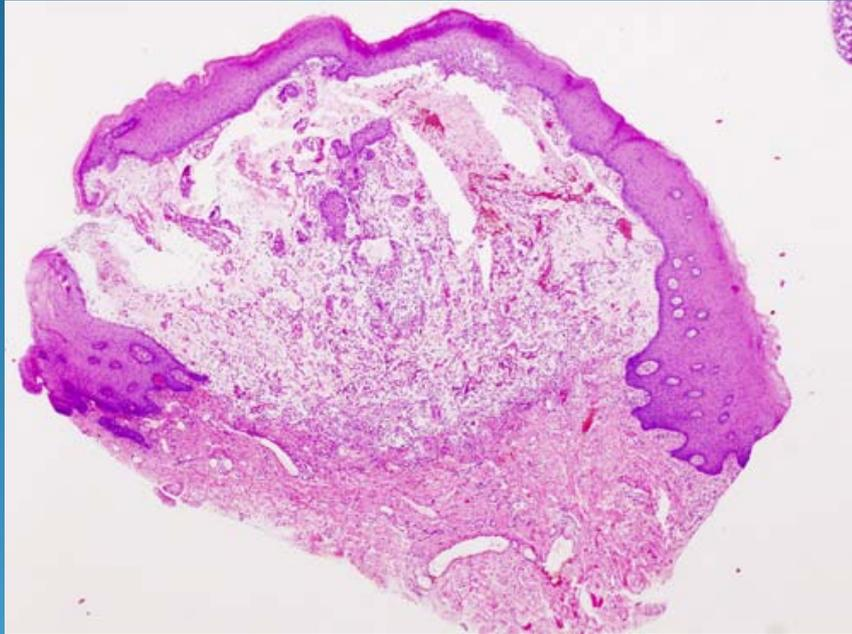

- Oral mucosa!
- Pool of mucin with no epithelial lining
- Muciphages
- Salivary glands adjacent with increased inflammation